#### Mandibular arch anatomical landmarks

### I. Limiting structures:

1- Labial frenum: It is a fold of mucous membrane. it is shorter and wider than the maxillary frenum, but is histologically and functionally similar. The frenum may be single or multiple; narrow or broad. It may contain fibrous band attached to the orbicularis oris muscle, therefore it may be active in mastication.

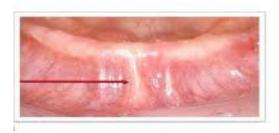

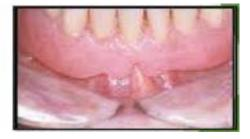

2- Labial sulcus (Labial vestibule): The labial flange space extending from the labial frenum to the buccal frenum in both sides, it is limited inferiorly by the mucous membrane reflection, internally by the residual ridge, and labially by the lower lip. It is very important to record adequate depth/width of vestibule, flange overextension causes instability/soreness and proper contouring gives optimal esthetics.

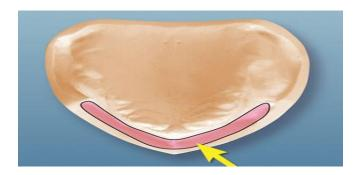

3- Buccal frenum: It is a fold or folds of mucous membrane extending from the buccal mucous membrane reflection to the slope or crest of the residual ridge in the region just distal to the cuspid eminence. This membrane may be single or double; broad U-shaped or sharp V-shaped, in anteroposterior direction. It must be molded and have enough space (notch) in the denture to prevent displacement as it may be activated in function by the muscles.

4-Buccal sulcus (Buccal vestibule): It is extended from the buccal frenum to the distal end of the arch (outside back corner of the retromolar pad), It is bounded externally by the cheek and internally by the residual ridge.

5- Lingual frenum: It is a fold of mucous membrane can be observed when the tip of the tongue is elevated. This, the lingual frenum, overlies the genioglossus muscle. This frenum is activated when the tongue is moved; therefore it must be molded well in the impression to prevent displacement of the denture or ulceration of the tissue.

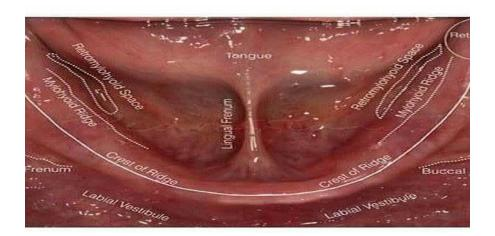

6- Alveolo-lingual sulcus (lingual vestibule): It is extended from the lingual frenum to the retromylohyoid curtain; it is bounded externally by the residual ridge and internally by the tongue. This space is filled by the lingual flange of the denture and can be divided into three parts:

Anterior region: It extends from the lingual frenum to the first premolar area (premylohyoid fossa) which produces premylohyoid eminence in the impression.

Middle region: It extends from the premylohyoid fossa to the distal end of the mylohyoid ridge; It is important in determining the contour of the lingual flange.

Posterior region: It extends from the distal end of the mylohyoid ridge to the retromylohyoid curtain. It is called retromylohyoid fossa; the lingual flange of the denture should extend laterally and fill the retromylohyoid fossa.

\* Proper recording of these regions give typical S-form of the lingual flange.

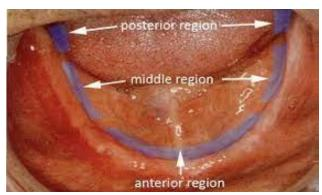

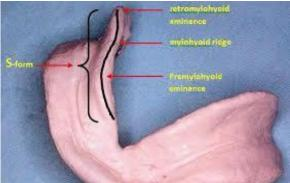

- 7- Retromolar pad: It is a pear-shaped area at the distal end of the mandibular residual ridge, containing loose connective tissue, glandular tissue. Two third of pad must be covered by the denture to perfect the border seal of the denture; also it is used as a guide for locating the level of occlusal plane, which must not be higher than half its vertical height.
- 8- Pterygomandibular raphe: It is union of buccinator and superior constrictor muscles extending from hamular process to retromolar pad, it is stretched during mouth opening.
- 9- External oblique line: It is a ridge of dense bone extending from just above the mental foramen coursing superiorly and distally, becoming continuous with the anterior border of the ramus. This line is the attachment site of the buccinator muscle. It is a guide for lateral termination of mandibular buccal flange. It shows a groove in impression.

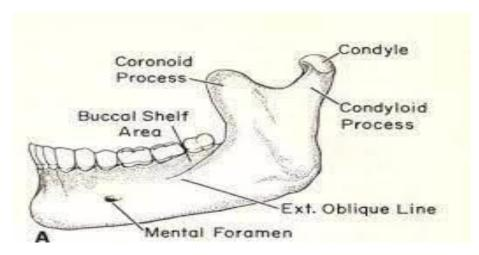

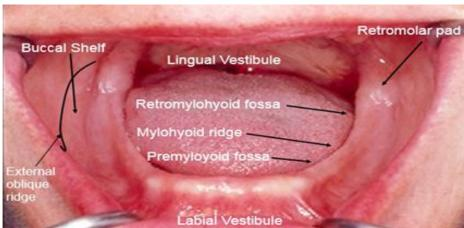

## **II- Supporting structures:**

# I. Primary stress bearing areas or supporting area:

**1. Buccal shelf area:** The area between the mandibular buccal frenum and the anterior border of the masseter muscle is known as buccal shelf area. It is bounded medially by the crest of the residual ridge, laterally by the external oblique line, anteriorly by the buccal frenum, distally by the retromolar pad. It serves as a primary stress bearing area for the mandibular denture because; it is covered by a layer of compact bone, wide and at right angle to the direction of vertical forces.

2. Retromolar pad area: It is a pear-shaped area at the distal end of the mandibular residual ridge, containing loose connective tissue, glandular tissue. Two third of pad must be covered by the denture to perfect the border seal of the denture; also it is used as a guide for locating the level of occlusal plane, which must not be higher than half its vertical height.

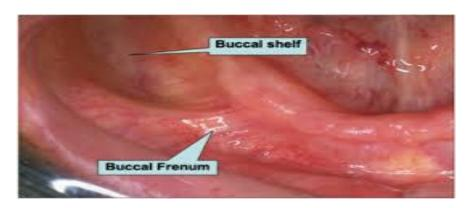

## II. Secondary stress bearing areas or supporting area:

Buccal and lingual slopes of residual ridge: The support for the lower denture is provided by the mandibular residual alveolar ridge and the soft tissue covering it. In most cases, the type of bone present at the crest of the lower edentulous foundation is cancellous as compared to the bone present at the surface of the slopes of the residual alveolar ridge which is cortical. Therefore, in spite of the submucosa having fibrous connective tissue at the crest, this area cannot bear the masticatory stress. Hence, the crest of the mandibular edentulous foundation is termed as the stress relief area.

#### **III- Relief areas:**

- 1- Crest of residual ridge: return to previous paragraph.
- **2- Mental foramen:** The anterior exit of the mandibular canal located on the external surface of the mandible between the first and second premolar area. In case of severe resorption, the foramen occupies a more superior position and the denture base must be relieved to prevent nerve compression and pain.

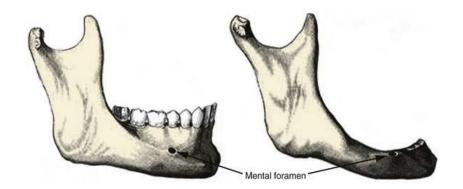

**3-Mylohyoid ridge (Internal oblique ridge):** It is sharp or irregular covered by the mucous membrane, it runs along the lingual surface of the mandible; anteriorly, the ridge lies close to the inferior border of the mandible; but become progressively higher on the posterior body of the mandible until it terminates just distal to the lingual tuberosity. The thin mucosa cover the mylohyoid ridge may get traumatized and should be relieved. The area under this ridge called undercut.

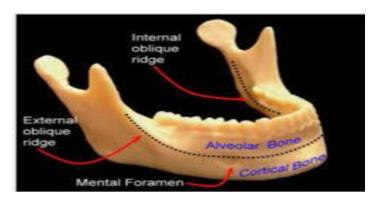

**4-Torus mandibularis:** It is a bony prominence on the lingual side, near the premolar region. It is covered by a thin mucosa. It is found in 6-8% of the population; 80% of these cases found bilaterally. It has to be relieved or surgically removed as decided by its size and extent.

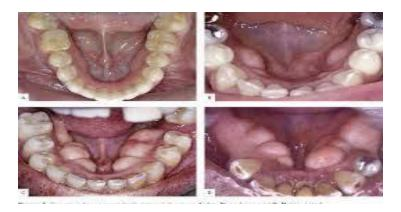

**5-Genial tubercles (Mental spine):** These are a pair of bony structures found anteriorly on the lingual side of the body of the mandible. In case of severe bone resorption, they may occupy more superior position, surgical correction may be needed. The superior tubercle gives attachment to the genioglossus muscle and the inferior one gives attachment to the geniohyoid muscle.

