**Department Of Dentistry** 

**Medical Biology** 

## Lec -2- Tissue

**The cell** is the basic structural, functional, and biological unit of all known living organisms.

# Tissues are aggregates or groups of cells organized to perform one or more specific functions

Tissues are made of two interacting components: cells and extracellular matrix (ECM).

The ECM consists of many kinds of molecules, most of which form complex structures, such as collagen fibrils and basement membranes.

The functions of ECM

- a- supports for the cells
- b- transporting nutrients to the cells, and
- c- carrying away their wastes and secretory products.

# There are four basic types of tissue :

- **1. Epithelium** (epithelial tissue): covers body surfaces, lines body cavities, and forms glands .
- 2. Connective tissue: underlies or supports the other three basic tissue
- 3. Muscle tissue: is made up of contractile cells and is responsible for movement
- **4. Nerve tissue**: receives, transmits information to control the activities of the body

## Epithelial tissues are thin tissues that covers a body surface or lines a body cavity.

They form the external skin, the inner lining of the mouth, digestive tract, secretory glands, the lining of hollow parts of every organ such as the heart, lungs, eyes, ears, the urogenital tract, as well as the brain and central canals of the spinal cord.

#### **Department Of Dentistry**

**Medical Biology** 

# Functions of epithelial tissue :

- 1- covering ,lining and Protection surface (skin)
- **2-**Absorption (tall columnar epithelium of intestine)
- **3-**Secretion (epithelia of glands)
- **4-**sensation (sensory cells)
- 5-contractility ( sweat and mammary glands)

Epithelial tissues consist of two types :-

A- Covering or lining epithelial tissues

# **B-** Glandular epithelial tissues

Classify Covering epithelial tissues covers the outer layers or lining of the organs, --- according to the number of cells layers classified to:-Simple epithelial tissue:-composed of only one layer based on basement membrane

1-Simple cuboidal epithelial tissue:-

Location: secretory ducts of small glands, kidney tubules

Function: allows secretion and absorption

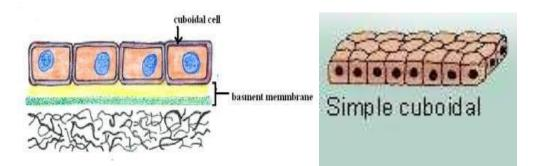

**Department Of Dentistry** 

2-Simple squamous epithelial tissue:-

Location: blood and lymphatic vessels being called endothelium, lining the abdominal and plural cavities called mesothelium.

Function: secrets lubricating substance, allows diffusion and filtration

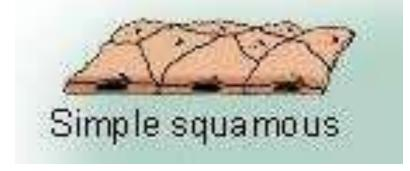

3-Simple columnar epithelial tissue :-

Location: bronchi, uterine tubes, uterus called ciliated columnar ; and cover digestive tract, bladder - called non ciliated columnar epithelium Function: allows absorbtion, secretes mucous and enzymes

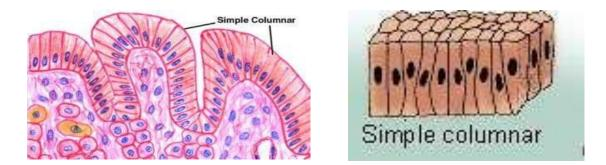

**4-Pseudostratified columnar epithelial tissue :-** are tissues formed by a single layer of cells that give the appearance of being made from multiple layers, especially when seen in cross section.

Several layers of nuclei suggest several layers of cells but in fact all cells are in contact with underlining extracellular matrix and show several layer of nuclei , composed of four types of cell.

#### **Department Of Dentistry**

Msc. Ata'a Khalil

**Medical Biology** 

# Location: trachea and most of the upper respiratory tract (ciliated cells) Function: secretes mucus which is moved with cilia

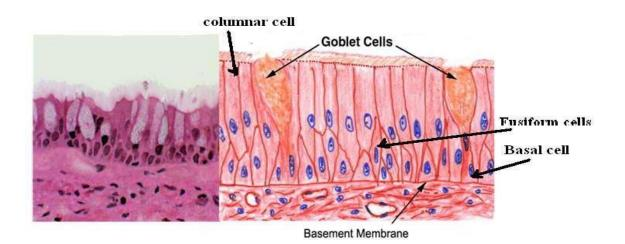

Stratified epithelial tissue :- Composed of more than one layer based on basement membrane. classified to :-

1-Stratified squamous epithelial tissue

There are two types of stratified squamous epithelial tissue:

- Non keratinized squamous epithelial tissue which is covering moist cavities such as mouth , esophagus , pharynx
- Keratinized squamous epithelial tissue found on exposed surface of the body such as the skin.

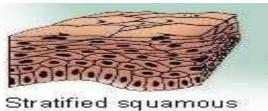

2- Stratified cuboidal epithelial tissue :- found in the large excretory ducts in the

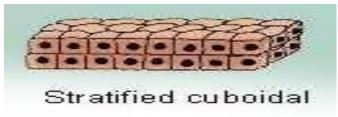

**Department Of Dentistry** 

salivary glands and pancreas.

3- Stratified columnar epithelial tissue

Is found in the fornix of conjunctiva while the ciliated Stratified columnar epithelial tissue is found in the larynx .

4-Transitional epithelial tissue

Is found exclusively in the passages of the urinary system .



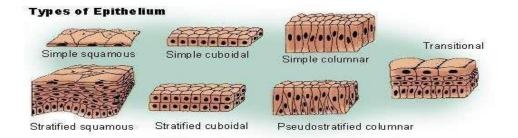

**Glandular tissue :** cells of the glands developed from epithelial tissue , according to the methods of secreted products of gland the glandular epithelial tissues classified to :

- A- Exocrine glands(excrete their product into ducts )like skin
- B- Endocrine glands(secret their products direct into circulatory system)
- C- Mixed glands (like pancreas)

**A-Exocrine gland :**have a secretory portion which contains the cells specialized for secretion and ducts which transport the secretion out of the gland .

**Department Of Dentistry** 

**Medical Biology** 

- According to the structure of the ducts:
  - Simple(un branched ).
  - Compound (two or more branched ).
- > According to the structure of secretory portion
- **Tubular** (either short or long and coiled )
- Acinar (round or globular ).

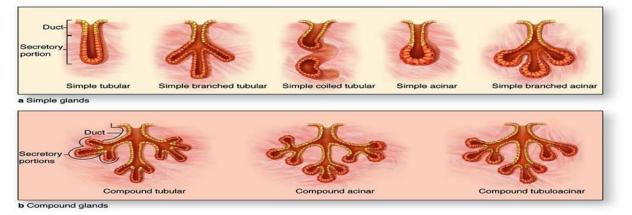

- > According to the way the secretory products leave the cell
- **Apocrine** ; the secretory products is typically a large lipid droplet and is discharged together with some of the apical cytoplasm Example; Mammary glands

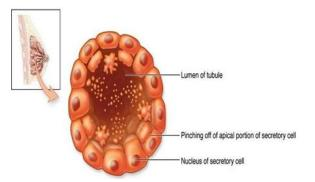

• **Merocrine ( Eccrine):** secrete product usually containing proteins by means of exocytosis at the apical end of the secretory cells Example; (*e.g.* salivary glands)

#### **Department Of Dentistry**

#### **Medical Biology**

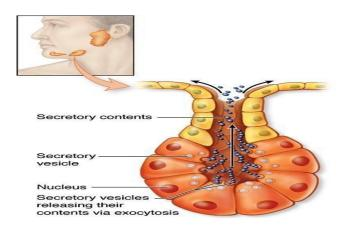

• **Holocrine :** the cell filling with secretory product and then the whole cell being disrupted and shed .Example: Sebaceous glands of skin.

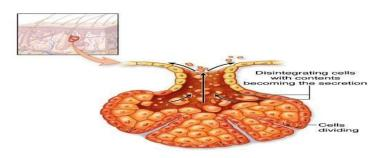

## **B. ENDOCRINE GLANDS**

• endocrine glands have not any ducts

• their specific products – hormones are released directly into the bloodstream.

- The major endocrine glands include:
- Pituitary, Hypothalamus thyroid, Parathyroid, Adrenal, Pancreas, Ovary (females), Testis (males)

**Department Of Dentistry** 

Msc. Ata'a Khalil

**Medical Biology** 

### 2- Connective tissue

Connective tissue is the most abundant and widely distributed tissue in the body . While some connective tissues are specialized ( bone , blood)

Functions of connective tissue include:

- Wound repair / inflammatory response
- mechanical support for other tissue
- Transport, immunological defense, energy reserve, haemopoiesis, and inflammation
- 3- **Muscular tissue** is composed of cells that have the special ability to shorten or contract in order to produce movement of the body parts

Muscle occurs in three distinct types: skeletal, smooth, and Cardiac muscle .

4- Nervous tissue is found in the brain, spinal cord, and nerves. It is responsible for coordinating and controlling many body

Department Of Medical Instrumentation

**Techniques Engineering** 

Anatomy and Physiology

Msc. Ata'a Khalil