

Assist lect. Hussain A. Razuqy



Lecturer 4

Phylum: Protozoa:

Protozoa classes in to

A-Amoebas.

B-Flagellates.

C-Ciliates,

d-Sporozoa.

Class: Sarcodina (Amoebae)

Amoebae, primitive unicellular microorganisms with a relatively simplelife cycle which can be divided into two stage:

- -Trophozoite: actively motile feeding stage.
- -Cyst: quiescent, resistant, infection stage.
- * Motility is accomplished by extension of pseudopodia (false foot).

1-*Entamoeba histolytica* (Amoebiasis)

Morphological Feature:

- a) **Trophozoite: Viable** trophozoite is vary in size, motility is rapid, progressive and unidirectional, through psedopoda.
- **b) Cyst:** Intestinal infections occur through the ingestion of a mature quadrinucleate cyst.

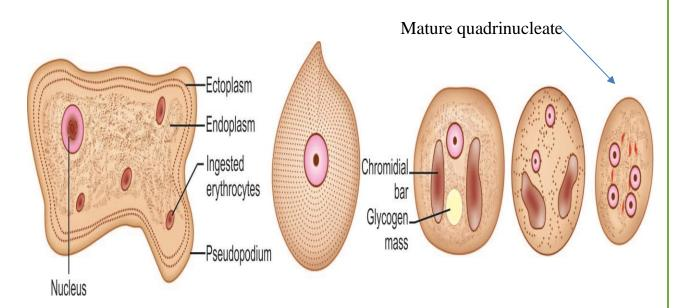



Assist lect. Hussain A. Razuqy



Lecturer 4

Laboratory diagnosis:

Examination of a fresh dysenteric faecal specimen. In the case of dysentery, however, RBC may be visible in the cytoplasm, and this feature is diagnostic for E. histolytica.

- -Causes \rightarrow amoebiasis disease.
- -Habitat \rightarrow large intestine.
- -Mode of transmission→ Man acquires infection by swallowing food and water contaminated with cysts.
- -Infection stage \rightarrow mature cyst.

2-Entamoeba coli (non-pathogenic)

It is considered a **nonpathogenic** with worldwide distribution. That frequently exists as a **commensal parasite** in the human gastrointestinal tract

Morphological Features:

- a) **Trophozoit:** Typically, the movements of trophozoit are sluggish, withbroad short pseudopodia and little locomotion.
- **b)** Cyst : The mature cyst (with more than four nuclei) having (1-8) nuclei is the distinctive stage to differentiate E. coli from the pathogenic E. histolytica.
- -Habitat → large intestine
- -Infection stage \rightarrow mature cyst
- -Mode of infection \rightarrow ingested food or water contaminated with cyst
- -Sample \rightarrow stool
- -Diagnostic stage \rightarrow cyst, trophozoit in stool.

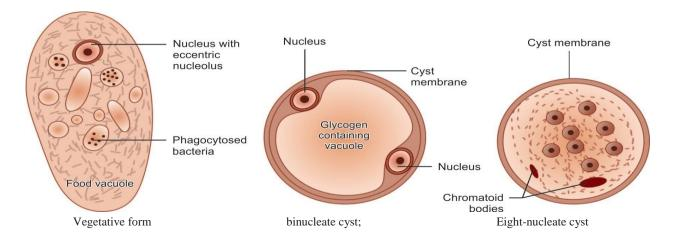



Assist lect. Hussain A. Razuqy



Lecturer 4

3-Entamoeba gingivalis

E.gingivalis occurring both in the mouth and in the genital tract.

Nonpathogenic, there is **no clinical symptoms** during and afterinfection by this parasite. Cyst formation is not present, only the trophozoits are formed -Habitate \rightarrow gum.

- -Infection stage \rightarrow trophozoite.
- -Mode of infection:
- 1. Contracted via mouth-to-mouth (kissing).
- 2. Droplet contamination.
- **3.** Sex intercourse.
- 4. Transmitted through contaminated drinking utensils.
- -Sample \rightarrow swab from the margins of the gum.
- -Diagnostic stage \rightarrow trophozoite.

Laboratory diagnosis: Examination of **one.** Mouth scraping, particularly from the gingival area. Also material from the **two.** Tonsillar crypts **three.** Pulmonary abscess as well as sputum may also be examined. In additionthe examination of **four.** Vaginal / cervical material may be performed to diagnose *E.gingivalis* present in the vaginal / cervical area.

4. Naegleria Fowleri:

It is the only species of genus *Naegleria*, whichinfects man. *N. fowleri* causes the disease primary amoebic meninges encephalitis (PAM), a brain infection that leads to destruction of braintissue

Morphology of *N* . *fowleri* occurs in three forms:

- 1. Cyst
- 2. Amoeboid trophozoite form showing rounded pseudopodia (lobopodia)
- 3. Flagellate trophozoite form the biflagellate form occurs when trophozoites are transferred to distilled water.

The life cycle of *N. fowleri* is completed in the external environment.

Laboratory Diagnosis: The diagnosis of PAM is based on the finding of motile *Naegleria* trophozoites in wet mounts of freshly-obtained CSF. Cysts are not found in CSF or brain.



Assist lect. Hussain A. Razuqy



Lecturer 4

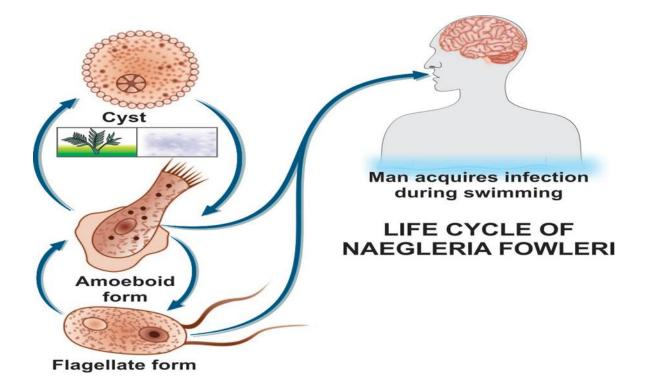

5- Acanthamoeba Species

Morphology *Acanthamoeba* exists as active trophozoite form and a resistant cystic form. *After inhalation of aerosol or dust containing trophozoites and cysts, the trophozoites reach the lungs and from there,they invade the central nervous system through the blood stream, producing **granulomatous amoebic encephalitis** (**GAE**).

-Causes \rightarrow (GAE): It is a serious infection of the brain and spinal cordthat typically occurs in persons with a compromised immune system.

GAE is believed to follow inhalation of the dried cysts.

-Mode of transmission→ Human beings acquire by inhalation of cyst ortrophozoite, ingestion of cysts, or through traumatized skin or eyes. - Infection stage → both trophozoites and cysts are infective.

Laboratory Diagnosis

*Diagnosis of amoebic keratitis: is made by demonstration of the cyst in corneal scrapings by wet mount, histology and culture. Growth can be obtained from corneal scrapings inoculated onnutrient agar,



Assist lect. Hussain A. Razuqy



Lecturer 4

overlaid with live or dead Escherichia coli and incubated at 30°C.

*Diagnosis of GAE: is made by demonstration of trophozoites and cystsin brain biopsy, culture, and immofluroscence microscopy using monoclonal antibodies. CSF shows lymphocytic pleocytosis, slightly elevated protein levels, and normal or slightly decreased glucose levels. CT scan of brain provides inconclusive findings

