

- قسم تقنيات الاشعة
  - المحاضرة الثانية
    - فسلجه عملی

## **Blood** smear

Assist. Lecturer Doa'a Adil Almusawi

**Assist. Lecturer** Douaa S. Altaee

2022-2023

A blood film or peripheral blood smear: is a blood test used to look for abnormalities in blood cells.

The three main blood cells that the test focuses on are

- 1.red cells\ which carry oxygen throughout your body
- 2.white cells\ which help your body fight infections and other inflammatory diseases
- 3.platelets\ which are important for blood clotting

• \*\*\*is a thin layer of <u>blood</u> smeared on a glass <u>microscope</u> <u>slide</u> and then stained in such a way as to allow the various blood cells to be examined microscopically.

## Purposes of Blood films: •

- 1.they are examined in the investigation of hematological (blood) disorders.
- 2. examining a blood smear is to check the size, shape, and number of three types of blood cells
- 3.and are routinely employed to look for blood parasites, such as those of malaria

## Preparation or procedure

1.Blood films are made by placing a drop of blood on one end of a slide, and using a *spreader slide* to disperse the blood over the slide's length.

\*\*The aim is to get a region, called a monolayer, where the cells are spaced far enough apart to be counted and differentiated

- 2. The slide is left to air dry, after which the blood is <u>fixed</u> to the slide by immersing it briefly in <u>methanol</u>.
- The fixative is essential for good staining and presentation of cellular detail.
- 3. After fixation, the slide is stained to distinguish the cells from each other.

- Routine analysis of blood in medical laboratories is usually performed on blood films stained with
- Romanowsky, Wright's, or Giemsa stain. Wright- Giemsa combination stain is also a popular choice or leishman stain.
- These stains allow for the detection of white blood cell, red blood cell, and platelet abnormalities

 Hematopathologists often use other specialized stains to aid in the differential diagnosis of blood disorders.

4. After staining leave the slid 5 min and then washing it with distal water, the monolayer is viewed under a microscope using magnification up to <u>100x</u>. Individual cells are examined and their morphology is characterized and recorded.

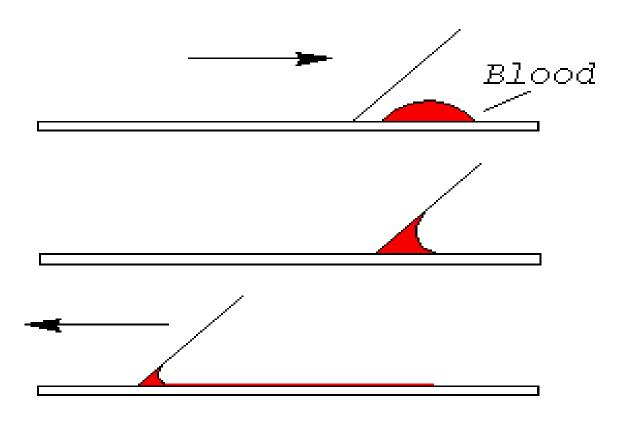

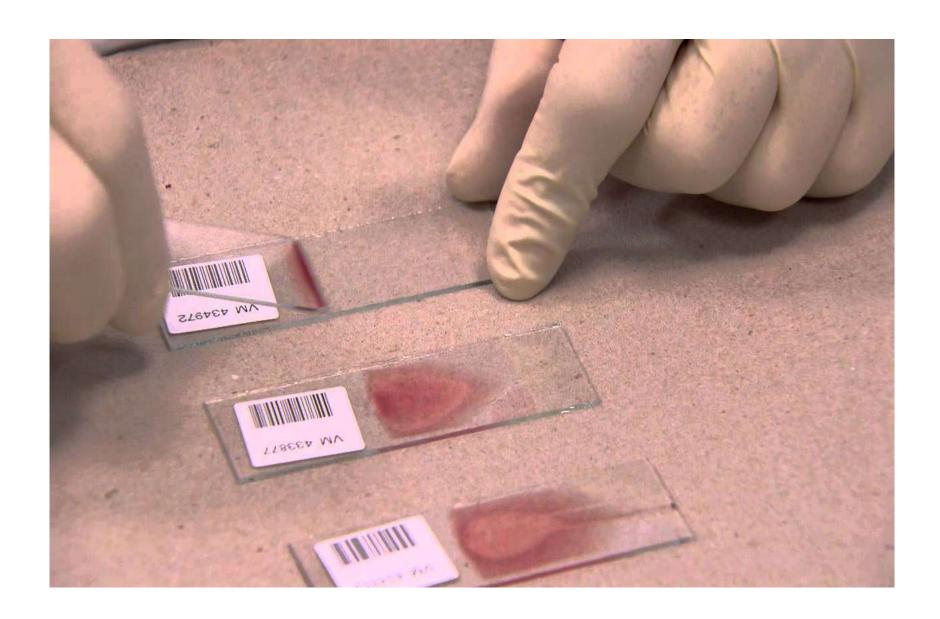

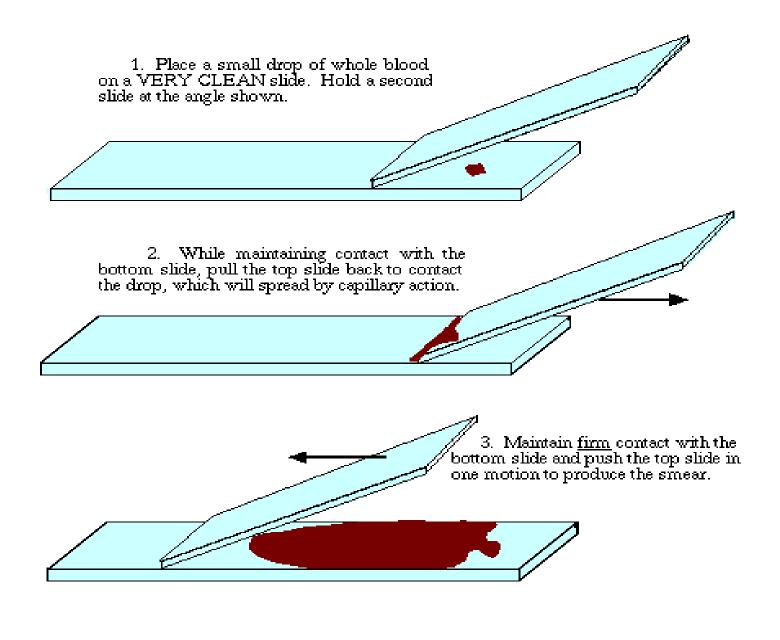

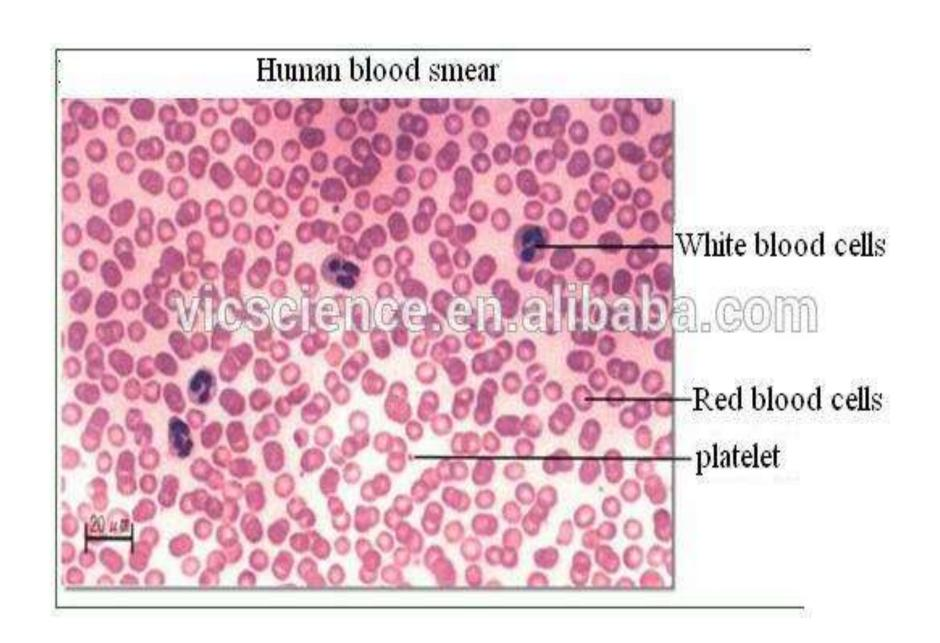

## Thankyou•